

Broomfield
VascLab

Hosp Number

Consultant IP

Date exam 10-05-2019

LOWER LIMB COLOUR DUPLEX VENOUS ASSESSMENT

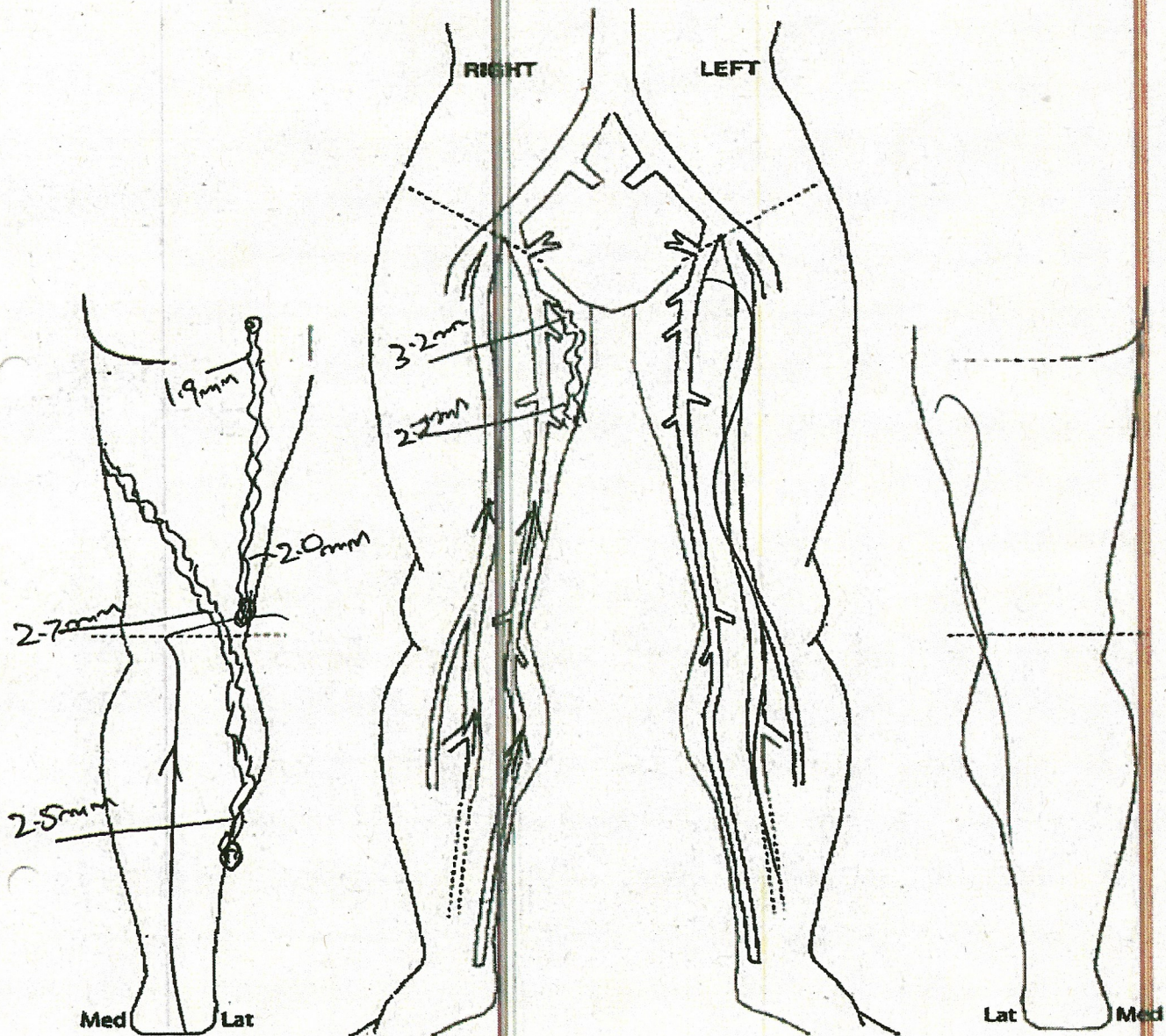

Right;

LSV,SSV and deep veins are patent and competent.

1-A small calibre superficial varicose vein arises from LSV below SFJ ,goes backwards and downwards behind lateral knee ,swings laterally to end in a perforator at lateral mid calf. (Diameter ranges from 2.5mm to 3.2mm)

2-Another tortuous vein arises from gluteal region and ends in a perforator behind knee , diameter 1.9mm to 2.0mm.

Scan performed and reported by: Ikhtlaq rana